

Available online at www.sciencedirect.com

ScienceDirect

journal homepage: http://www.journals.elsevier.com/ hellenic-journal-of-cardiology/



LETTER TO THE EDITOR

Is there a place for corticosteroids in the therapy of infective endocarditis? Report of a case and review



KFYWORDS

Infective endocarditis; Corticosteroids; Enterococcus faecalis; Immunotherapy

Infective endocarditis (IE) is a lethal infection even in the era of antibiotic therapy and cardiovascular surgery. The clinical course of IE varies from an uncomplicated infection with minor valve damage to a fulminant life-threatening condition. Although immunological phenomena are present in IE there is no clinical evidence on the use of immunomodulatory therapies. Is immunomodulation beneficial or harmful in IE? We present a case of a successful outcome of a patient with IE to whom corticosteroids were given along with antimicrobial treatment.

Case-report: A 42 year old man was diagnosed with IE by Enterococcus faecalis according to the DUKE criteria. The patient had a history of Bentall type surgery three years ago because of acute aortic dissection in Marfan syndrome. Echocardiography detected a slight paravalvular leakage of the prosthetic aortic valve along with a 11mm zonular aortic vegetation that had prolapsed into the left ventricular outflow area (Figure 1). Pulmonary artery systolic pressure was 15mmHg and left ventricular cardiac ejection fraction was 60%. No immunological complications of IE were present. The patient was given ampicillin (12gr/24h) plus gentamicin 1mg/kg/24h. An initial partial remission of fever was achieved, but fever relapsed (39°C) on the 4th day of treatment. Simultaneously the patient developed a fulminant purpuric macular rash without demasquation or skin detachment that progressed from the trunk and the chest to the distal extremities. Peripheral blood eosinophilia (14%) both with slightly elevated liver enzymes were detected. No RBC casts were found on urine analysis. Blood cultures at that time were sterile and no new sign or symptom compatible with IE was found. Because of the rapid onset and expansion of the skin reaction, the severity of clinical appearance and the organ involvement, the patient was given prednisolone at a dose of 1mg/kg/day. Amoxicillin was substituted by linezolid because of the probability of b-lactam allergy. Following corticosteroid administration, skin lesions resolved within fifteen days leaving a mild skin hyperpigmentation. Prednisolone was discontinued 30 days latter including dose tapering. On day 15, linezolid was substituted by vancomycin because of a relevant myelosupression event. The patient completed a 6-week antimicrobial course and was discharged in good clinical condition. There were no complications from the use of corticosteroids. An echocardiography examination at discharge did not reveal vegetations but only a slight paravalvular regurgitation without valve insufficiency (Figure 2). A 32-months follow up did not evidenced IE relapse or any other cardiac sustained abnormality.

Discussion

There is no official guideline for the administration of corticosteroids in patients with IE, but sporadic reports on the successful outcome of patients with IE under corticosteroids. Methyl-prednisolone (0.5g daily for 3 days followed by 30, 20 and 10 mg for the consecutive 3 days) was correlated to normalization of serum inflammatory markers and restoration of renal insufficiency in a patient with IE-dependent glomerulonepohritis. Successful administration of prednisone (60-80mg daily) in 3 patients with immunemediated renal insufficiency and in 2 patients with Austrian syndrome was reported. The common denominator in all cases was the microbiological cure and the successful outcome of IE. Therefore, it is possible that corticosteroids influence the clinical course of IE, but how? Bacterial adherence to activated endothelial cells stimulate

Peer review under responsibility of Hellenic Society of Cardiology.

94 Letter to the editor

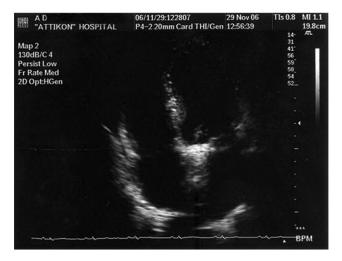

Figure 1 Echocardiographic detection of vegetation on aortic valve. Vegetation at diagnosis.

monocytes to produce cytokine like IL-6 and procoagulant factors, hereby forming the vegetation on the endocardium. 1,6 Corticosteroids modulate cytokine production by inhibition of transcription factors as nuclear factor kB (NFKB) and activated protein 1, of inflammatory prostaglandins and of lymphocytes apoptosis. In a methicillinresistant Staphylococcus aureus (MRSA) animal experimental IE model, a combination of vancomycin plus corticosteroids was associated with less severe histopathological valve lesions compared to treatment with vancomycin alone.8 In a methicillin-sensitive Staphylococcus aureus (MSSA) IE animal model, the addition of dexamethasone to antimicrobial therapy significantly reduced blood TNFalpha levels compared to the control. Echocardiography and histology showed less valve damage and cardiac dysfunction in the combined group even after discontinuation of treatment which was attributed to the inhibition of collagen synthesis by dexamethasone. In an older streptococcal IE model affecting tricuspid valve, dexamethasone

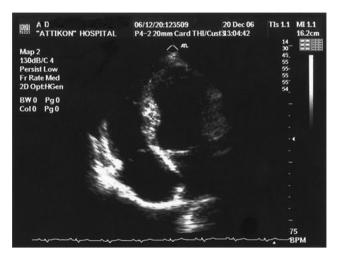

Figure 2 Echocardiographic detection of vegetation on aortic valve. Vegetation disappeared in re-evaluation at the end of treatment.

also prevented valve damage. 10 Mortality was not affected by the addition of dexamethasone in these experimental studies. $^{8-10}$

In conclusion, as randomized clinical trials are not available, information on the role of corticosteroids in IE are derived from experimental studies and case-studies. Well-designed multi-center international clinical trials are required in order to evaluate the use of corticosteroids in IE. This issue is important at the era of new manifestations of the disease, such as emerging implantable cardiac device IE.¹¹ Surgical treatment for IE is by all means essential in the majority of cases, as it improves survival.¹² Probably, corticosteroids in well-established doses could enhance the favorable outcome of patients operated for IE.

Conflict of interest

No author has any conflict of interest to disclose. No financial support was provided.

References

- 1. Moreillon P, Que YA. Infective endocarditis. *Lancet*. 2004;363: 139–419.
- Durack DT, Lukes AS, Bright DK. The Duke endocarditis service. New criteria for diagnosis of infective endocarditis: utilization of specific echocardiographic findings. Am J Med. 1994;96: 2000–2009.
- Koya D, Shibuya K, Kikkawa R, et al. Successful recovery of infective endocarditis-induced rapidly progressive glomerulonephritis by steroid therapy combined with antibiotics: a case report. *BMC Nephrology*. 2004;5:18. http://dx.doi.org/10. 1186/147I-2369-5-18.
- Le Moing V, Lacassin F, Delahousse M, et al. Use of corticosteroids in glomerulonephritis related to infective endocarditis: three cases and review. Clin Infect Dis. 1999;28: 1057–1061.
- Cheyron D'y, Lesage A, Le Page O, et al. Corticosteroids as adjunctive treatment in Austrian's syndrome (pneumococcal endocarditis, meningitis and pneumonia): reports of two cases and review of the literature. J Clin Pathol. 2003;56:879–881.
- Siaperas P, Pefanis A, Iliopoulos D, et al. Evidence of less severe aortic valve destruction after treatment of experimental Staphylococcal endocarditis with vancomycin and dexamethasone. Antimicrob Agent Chemother. 2001;45:3531—3537.
- Skiadas I, Pefanis A, Papalois A, et al. Dexamethasone as adjuvant therapy to moxifloxacin attenuates valve destruction in experimental aortic valve endocarditis due to Staphylococcus aureus. Antimicrob Agents Chemother. 2007;51: 2848–2854.
- 8. Veltrop M, Bancsi F, Bertina M, et al. Role of monocytes in experimental *Staphylococcus aureus* endocarditis. *Infect Immun*. 2000;68:4818—4821.
- Tuckermann JP, Kleiman A, McPherson KC, et al. Molecular mechanisms of glucocorticoids in the control of inflammation and lymphocyte apoptosis. Critical Reviews in Clinical Laboratory Sciences. 2005;42:71–104.
- Francioli PB, Freedman LR. Streptococcal infection of endocardial and other intravascular vegetations in rabbits: natural history and effect of dexamethasone. *Infect Immun.* 1979;24: 483–491.
- Sideris S, Kasiakogias A, Pirounaki M, et al. Transvenous extraction of cardiac rhythm device leads: a report of the experience from a single referral centre in Greece. Hellenic J Cardiol. 2015;56:55–60.

Letter to the editor 95

12. Spiliopoulos K, Giamouzis G, Haschemi A, et al. Surgical management of infective endocarditis: early and long-term mortality analysis. single-center experience and brief literature review. *Hellenic J Cardiol*. 2014;55:462—467.

Efthymia Giannitsioti, MD, PhD *,a Konstantinos Protopapas^a 4th Department of Internal Medicine, EKPA ATTIKON University General Hospital, University Athens, Greece

Michael Makris, MD, PhD ^a Allergy Unit, Second Department of Dermatology and Venereology, EKPA ATTIKON University General Hospital, Athens, Greece

Fotios Panou, MD ^a 2nd Department of Cardiology, ATTIKON University General Hospital, EKPA, Athens, Greece

Ekaterini Avgeropoulou, MD ^a Cardiology Department, Ippokrateio General Hospital, Athens, Greece Ioannis Deliolanis, MD ^a
4th Department of Internal Medicine, EKPA ATTIKON
University General Hospital, University Athens, Greece
Microbiology Laboratory, Laikon General Hospital, Athens,
Greece

Helen Giamarellou, MD, PhD ^a 4th Department of Internal Medicine, EKPA ATTIKON University General Hospital, University Athens, Greece

6th Department of Internal Medicine, YGEIA General Hospital, Athens, Greece

*Corresponding author. Efthymia Giannitsioti, MD, PhD, 4th Department of Internal Medicine, University Medical School of Athens ATTIKON University General Hospital, Rimini 1, 12462 Athens, Greece. Tel.: +30 2105831444, +30 6977027390; fax: +30 2105326446.

E-mail address: gianiemi@hotmail.com (E. Giannitsioti)

15 February 2016 Available online 8 February 2017

 $^{^{\}rm a}$ All authors have contributed and approved the final version of this manuscript.